

## Space Closure with Precimax Bracket

### Pre-Treatment



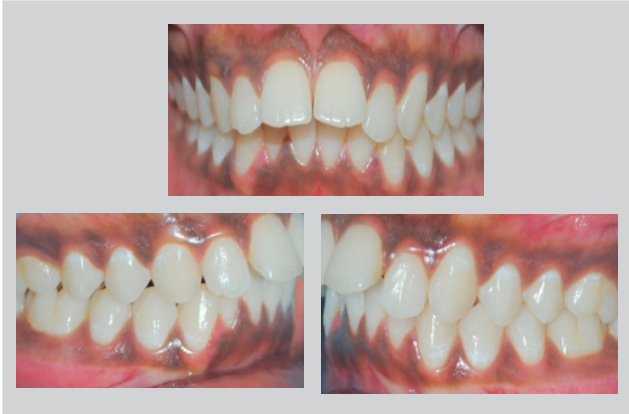

### Mid-Treatment



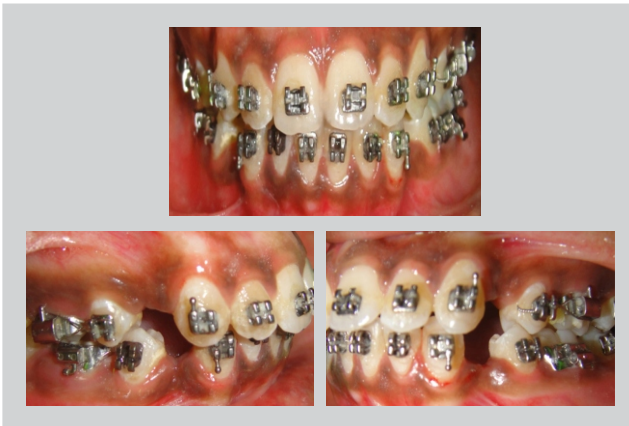

### Post-Treatment



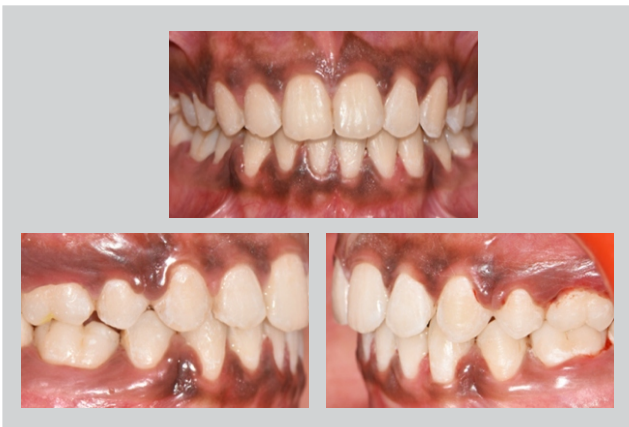

## Product used : Precimax Bracket



### About The case

*Patient Name : Pallavi Kolekar*

*Age/Gender : 18/F*

*Diagnosis : Angles Class I Div. I Malocclusion with proclined anteriors*

*Treatment Plan : To be treated as an extraction case (14, 24,34,44)*

*A patient has forwardly placed upper front teeth.*

### Outcome & Doctor's Comment

*D Tech MBT Precimax Bracket was used and the case was treated as 14,24,34 and 44 extraction .Space closure was also done using same bracket.*

*"Brackets are very good in quality .Even its sliding movement is very fine. Provides good amount for shear bond strength. No opening of slots."*

### About the Doctor

*Dr Suyog Shendage is reputed MDS*

*Orthodontist practising in Pune since 2014.*

*He has mastered in Lingual Orthodontics & Aligner therapy. Currently practising as Asst. Professor in DY Patil Dental University Pune*

*He's own practice in Vishrantwadi, Pune and working as Consultant Orthodontist*

*near about 40 clinics in Pune.*

